

Module 5 LO8

Vertebral Column: Thoracic Vertebrae

Dr. Lisa Brinn

lbrinn@fiu.edu

8. Thoracic Vertebrae

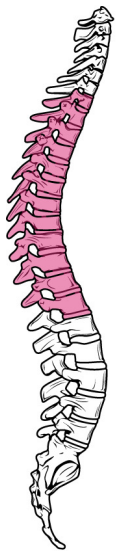

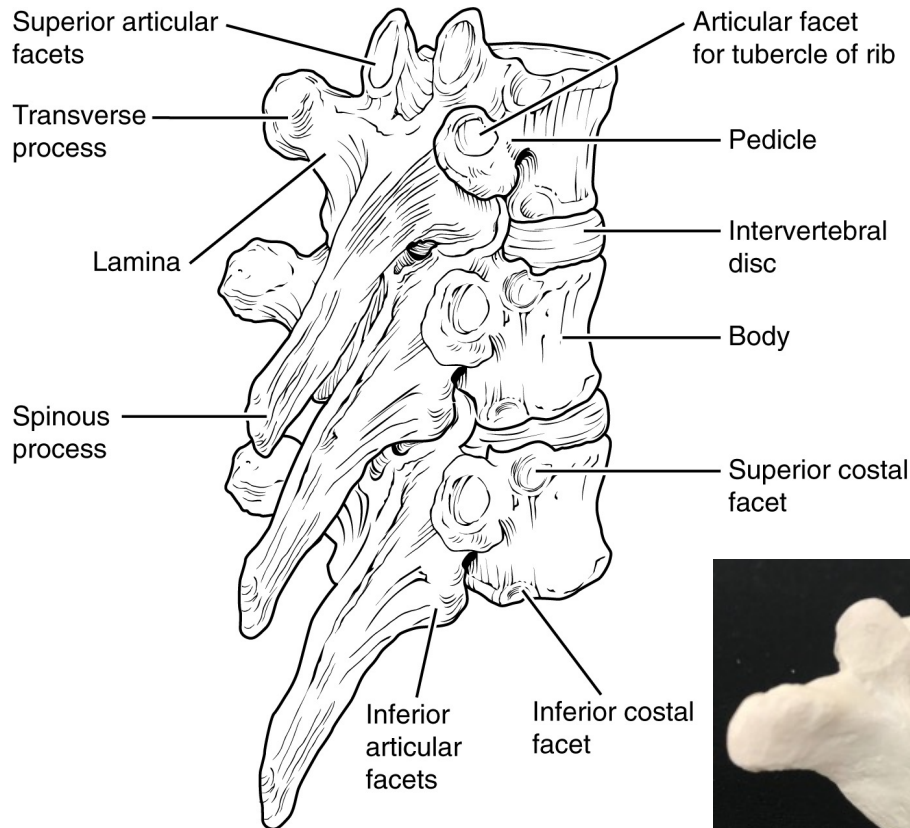

POSTERIOR-LATERAL



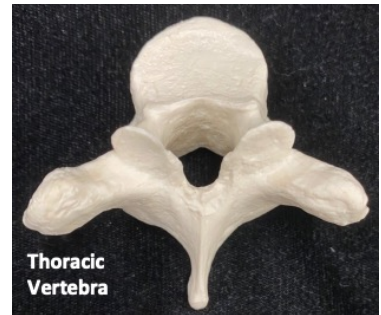

Thoracic Vertebra

POSTERIOR-SUPERIOR



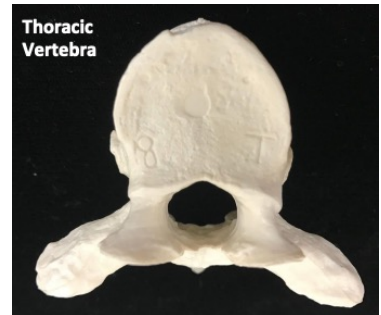

Thoracic Vertebra

SUPERIOR



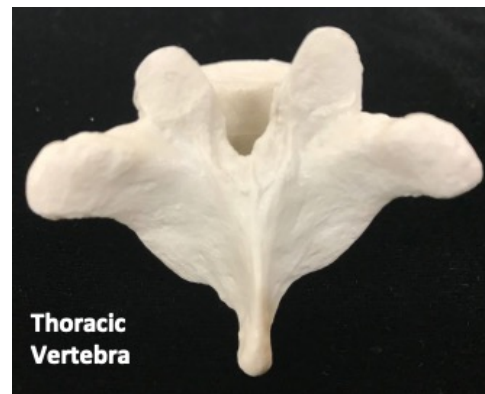

Thoracic Vertebra

POSTERIOR



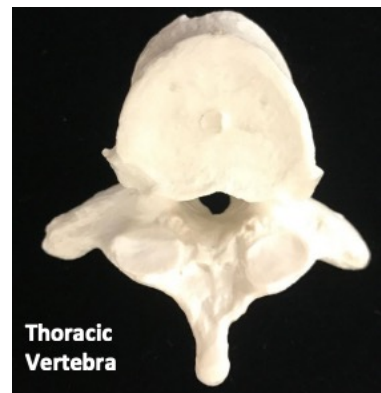

Thoracic Vertebra

INFERIOR

Articulation Between Thoracic Vertebrae & Ribs



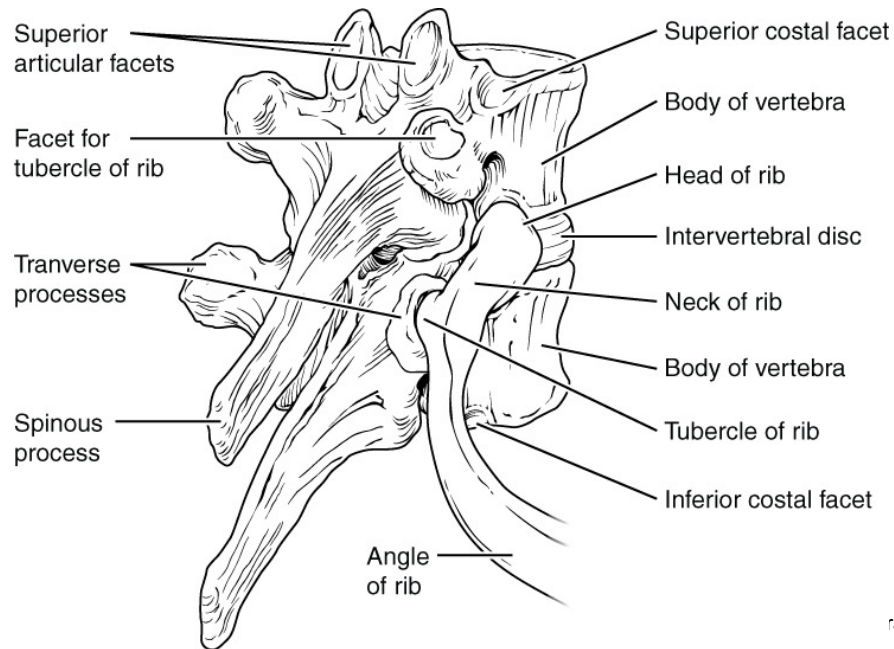

POSTERIOR-LATERAL

